Endocrine

Breast

Adipose Tissue

Special Stains

2018 Spring

ENDOCRINE SYSTEM

-Endocrinology is the study of hormones, their receptors and the intracellular signaling pathways they invoke.

-The endocrine system is composed of ductless glands that produce hormones. -Hormones are regulatory chemicals that are secreted into the bloodstream. Hormones induce a change in cellular metabolism.

-Distinct endocrine organs are scattered throughout the body.

-In addition to the classical endocrine organs, many other cells in the body secrete hormones. Myocytes in the atria of the heart and scattered epithelial cells in the stomach and intestine are examples of what is sometimes called the "diffuse" endocrine system.

http://www.westmont.edu/~tanowitz/Lectures/EndocrinePhys.html

http://arbl.cvmbs.colostate.edu/hbooks/pathphys/endocrine/basics/ overview.html

http://users.rcn.com/jkimball.ma.ultranet/BiologyPages/

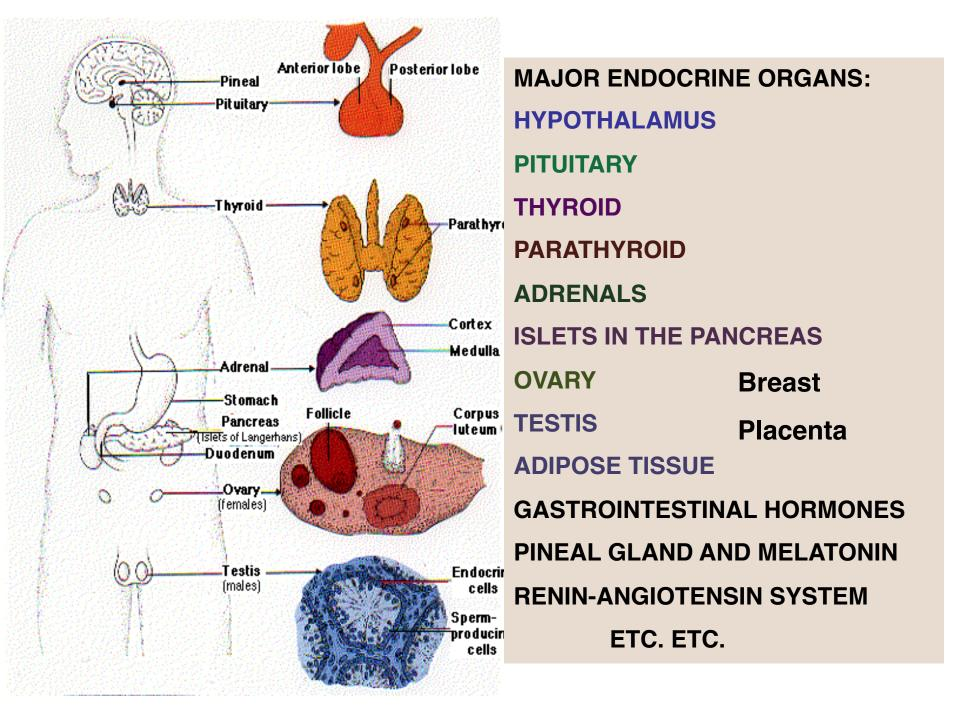

http://arbl.cvmbs.colostate.edu/hbooks/pathphys/endocrine/basics/overview.html

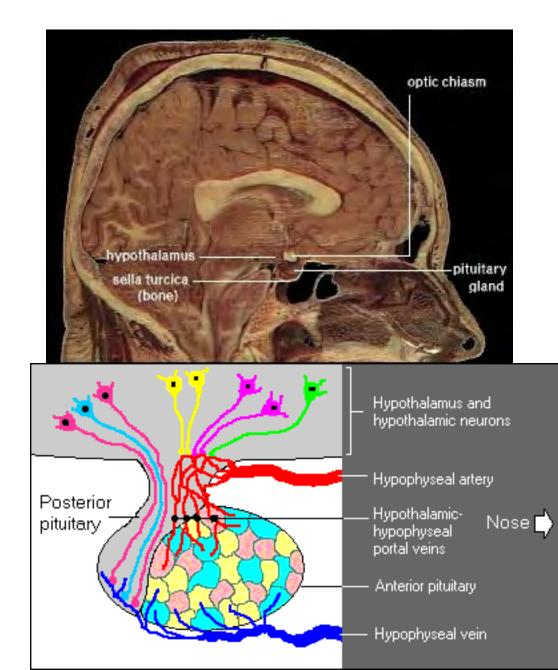

Hypothalamus : the neurosecretory neurons secrete hormones that strictly control the hormones from the anterior pituitary. There are releasing hormones and inhibitory hormones

One of the most important functions of the hypothalamus is to link the nervous system to the endocrine system via the pituitary gland (hypophysis).

Pituitary

-adenohypophysis -neurohypophysis The Hypothalamus is responsible for certain metabolic processes and other activities of the Autonomic Nervous System.

It synthesizes and secretes neurohormones, often called hypothalamicreleasing hormones, and these in turn stimulate or inhibit the secretion of pituitary hormones.

The Hypothalamus controls Blood pressure, Body temperature, hunger, thirst, fatigue, anger, and circadian cycles.

The hypothalamus controls body weight and appetite, but it is not entirely clear how. Sensory inputs, including taste, smell, and gut distension, all tell the hypothalamus if we are hungry, full, or smelling a steak. Yet it is mysterious how we are able to vary our eating habits day to day and yet maintain about the same weight (sometimes despite all efforts to the contrary!) -- leptin gene

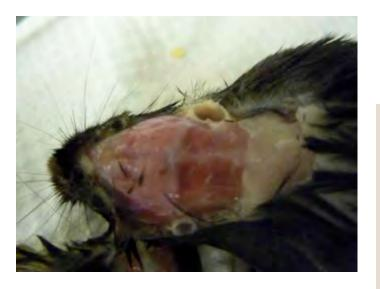

The Pituitary

In the mouse, after fixation perfusion of the animal, Remove the top of the mouse skull and expose the Brain

Remove the brain to expose the Sella turcica which holds the Pituitary

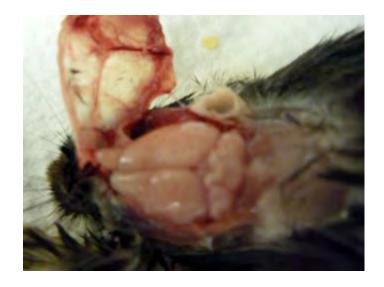

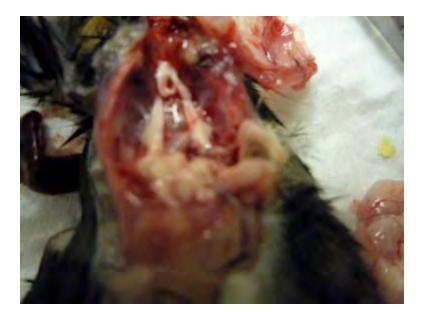

The **pituitary gland**, or **hypophysis**, is an endocrine gland about the size of a pea that sits in the small, bony cavity (sella turcica) at the base of the brain .

The pituitary gland secretes hormones regulating a wide variety of bodily activities, including trophic hormones that stimulate other endocrine glands.

For a while, this led scientists to call it the *master gland*, but now we know that it is in fact regulated by hormones released from the hypothalamus .

The pituitary gland is physically attached to the brain by the **pituitary**, or **hypophyseal stalk** connected with the median eminence.

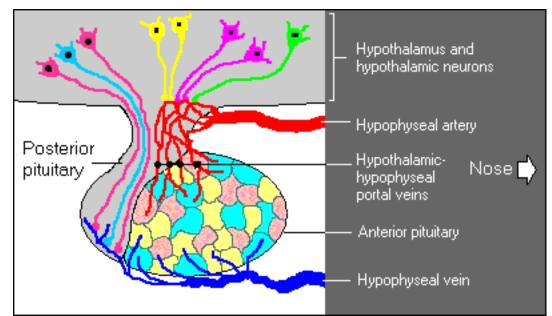

Human Pituitary

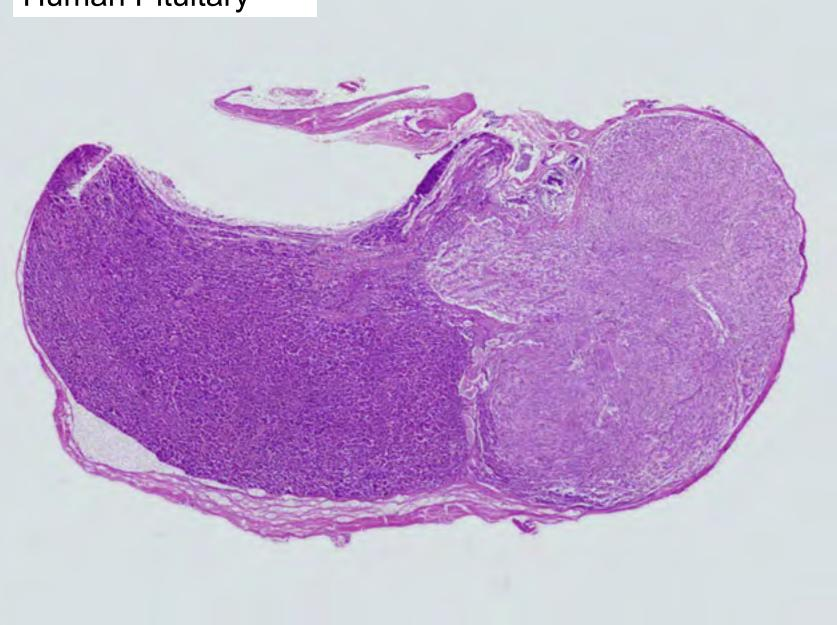

Histology of mouse Pituitary

Posterior pituitary or Neurohypophysis

Anterior pituitary or Adenohypophysis

Human Pituitary

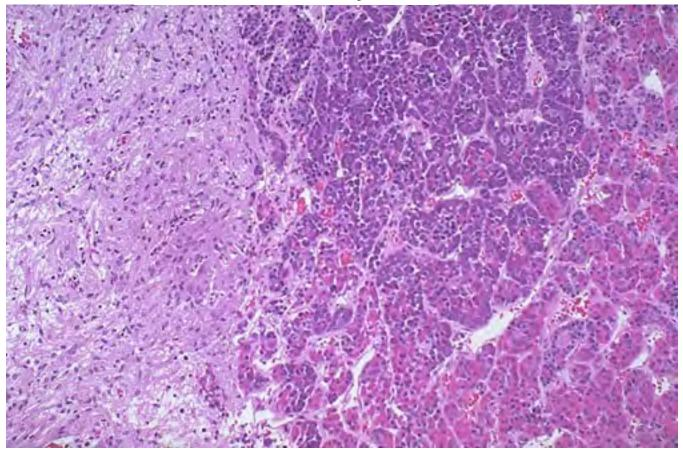

Neurohypophysis: - is made up of unmyelinated axons from hypothalamic neurosecretory neurons. About 100,000 axons participate in this process to form the posterior pituitary. In addition to axons, the neurohypophysis contains glial cells and other poorly-defined cells called called pituicytes.

-secretes

-oxytocin : principal actions :

--stimulating contractions of the uterus at the time of birth --stimulating release of milk when the baby begins to suckle - antidiuretic hormone: also known as arginine vasopressin. ADH acts on the collecting ducts of the kidney to facilitate the reabsorption of water into the blood. This it acts to reduce the volume of urine formed (giving it its name of antidiuretic hormone)

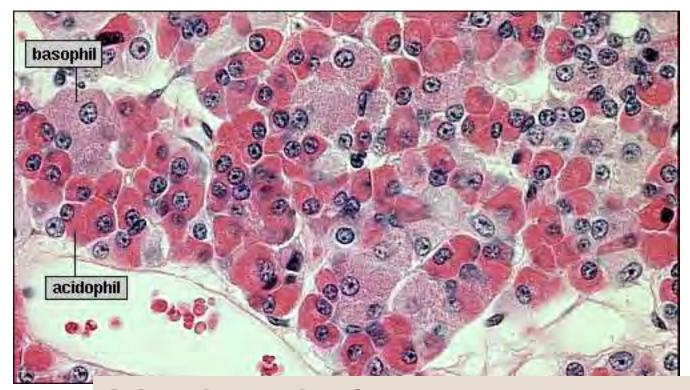

Adenohypophysis of the pituitary has three cell types: Acidophils, basophils and chromophobes

Acidophils: - growth hormone

- prolactin

Basophils: -thyroid stimulating hormone, (TSH)

-luteinizing or follicle stimulating hormone (LH or FSH)

-adrenocorticotrophic hormone (ACTH)

Chromophobes: Stem cells ? Degenerated cells

Pituitary adenomas are tumors that occur in the pituitary gland , and account for about 10% of intracranial neoplasms . May or may not be hormone producing

Thyroid : adenomas: About one in 10 people are found to have solitary thyroid nodules . Investigation is required because a small percentage of these are malignant. Biopsy usually confirms the growth to be an adenoma, but sometimes, excision at surgery is required

Adrenal: adenomas too

Malignancies

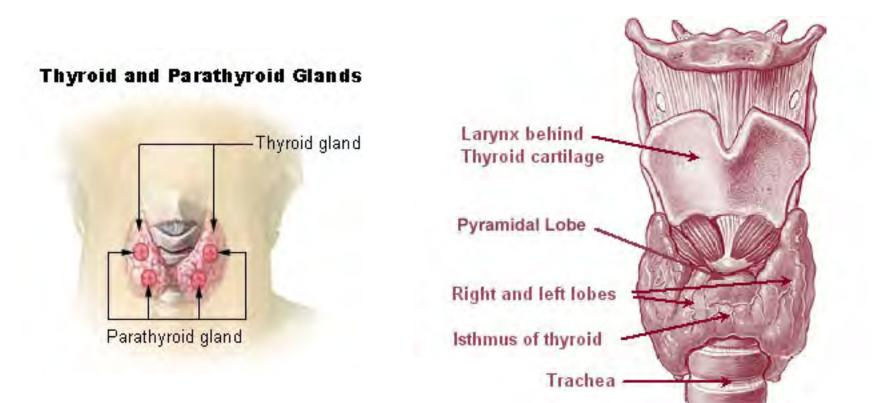

The **thyroid** (from the Greek word for "shield", after its shape) is one of the larger endocrine glands in the body. It is a double-lobed structure located in the neck and produces hormones , principally thyroxine (T 4) and triiodothyronine (T 3), that regulate the rate of metabolism and affect the growth and rate of function of many other systems in the body. The hormone calcitonin is also produced and controls calcium blood levels. Iodine is necessary for the production of both hormones. Hyperthyroidism (overactive thyroid) and hypothyroidism (underactive thyroid) are the most common problems of the thyroid gland.

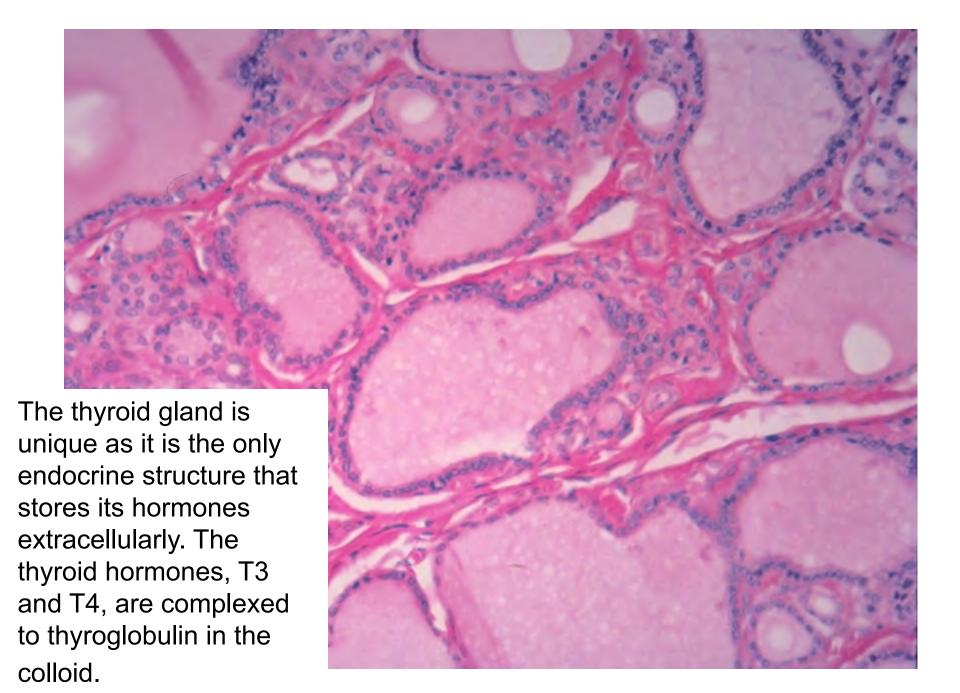

Thyroid and Parathyroid

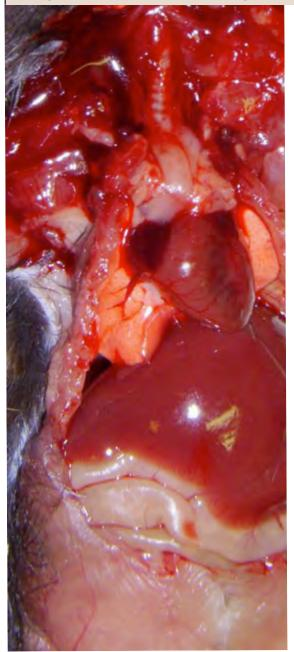

These are found in sections of the mouse trachea

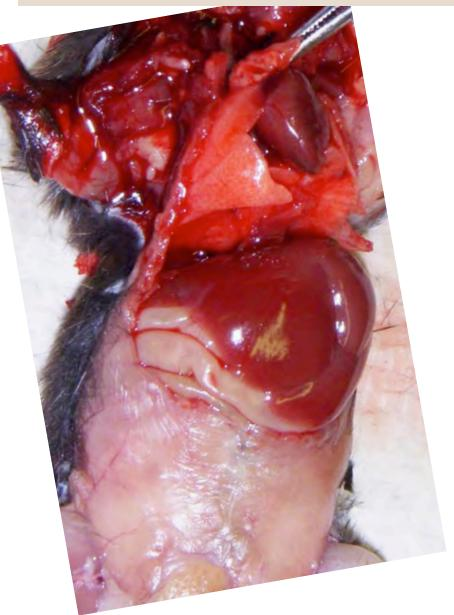

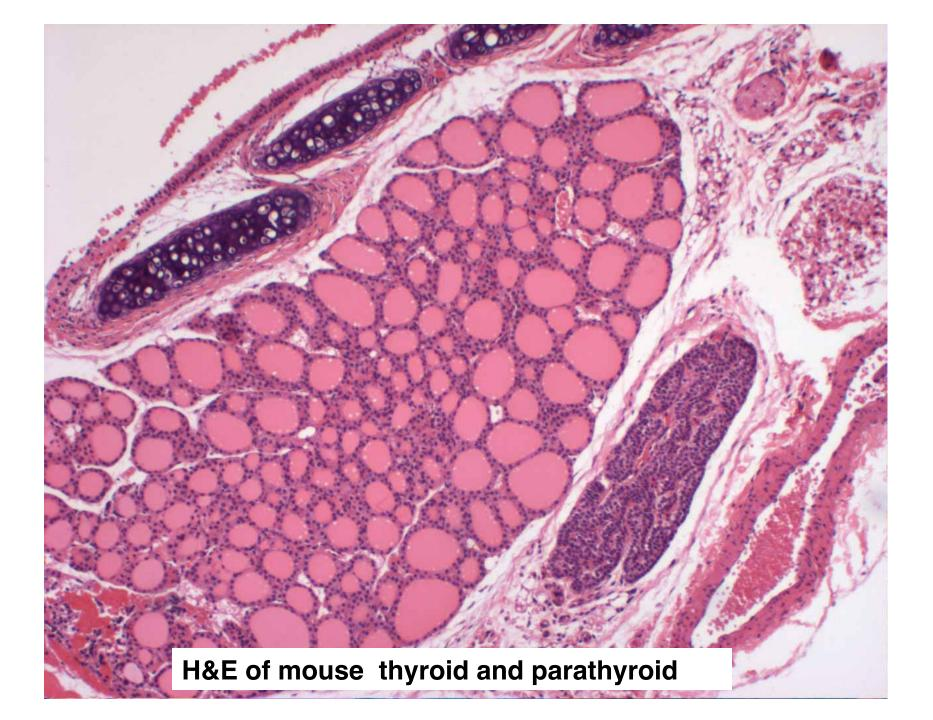

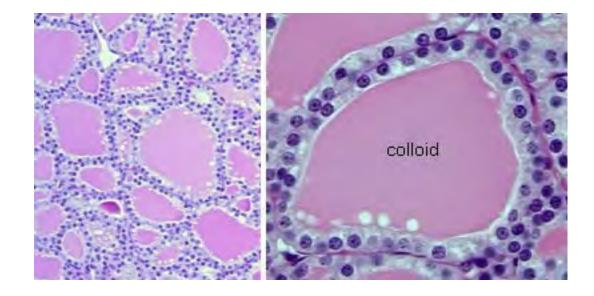

THYROID epithelial cells - the cells responsible for synthesis of thyroid hormones - are arranged in spheres called *thyroid follicles*. Follicles are filled with *colloid*, a proteinaceous depot of thyroid hormone precursor. In the low (left) and high-magnification (right) images of thyroid, follicles are cut in cross section at different levels, appearing as roughly circular forms of varying size. In standard histologic preparations such as these, colloid stains pink.

In addition to thyroid epithelial cells, the thyroid gland houses one other important endocrine cell. Nestled in spaces between thyroid follicles are *parafollicular or C cells*, which secrete the hormone calcitonin.

The parathyroid glands were discovered by Ivar Sandstrom, a Swedish medical student, in 1880. [1] It was the last major organ to be be recognized in humans.

Human parathyroid glands The parathyroid glands are four small glands located on the posterior (closer to the back) surface of the thyroid gland. They distinguish themselves from the thyroid gland histologically as they contain two types of cells- parathyroid chief cells and oxyphil cells .

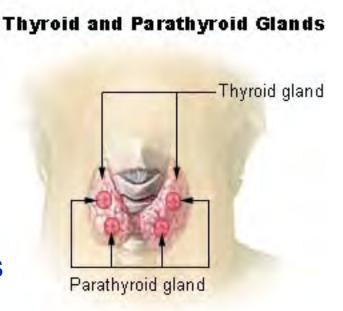

The sole purpose of the **parathyroid glands** is to regulate the calcium level in our bodies within a very narrow range so that the nervous and muscular systems can function properly.

Parathyroid hormone is a small protein that takes part in the control of calcium and phosphorus homeostasis, as well as bone physiology.

When blood calcium levels drop below a certain point, calcium-sensing receptors in the parathyroid gland are activated to release hormone into the blood.

It then stimulates osteoclasts to break down bone and release calcium into the blood.

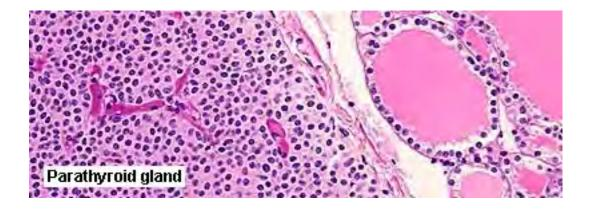

The structure of a parathyroid gland is distinctly different from a thyroid gland. The cells that synthesize and secrete parathyroid hormone are arranged in dense cords or nests around abundant capillaries. *The image shows a section of a parathyroid gland on the left, associated with thyroid gland (note the follicles) on the right.*

Parathyroid hormone and calcitonin participate in control of calcium and phosphorus homeostasis and have significant effects on bone physiology.

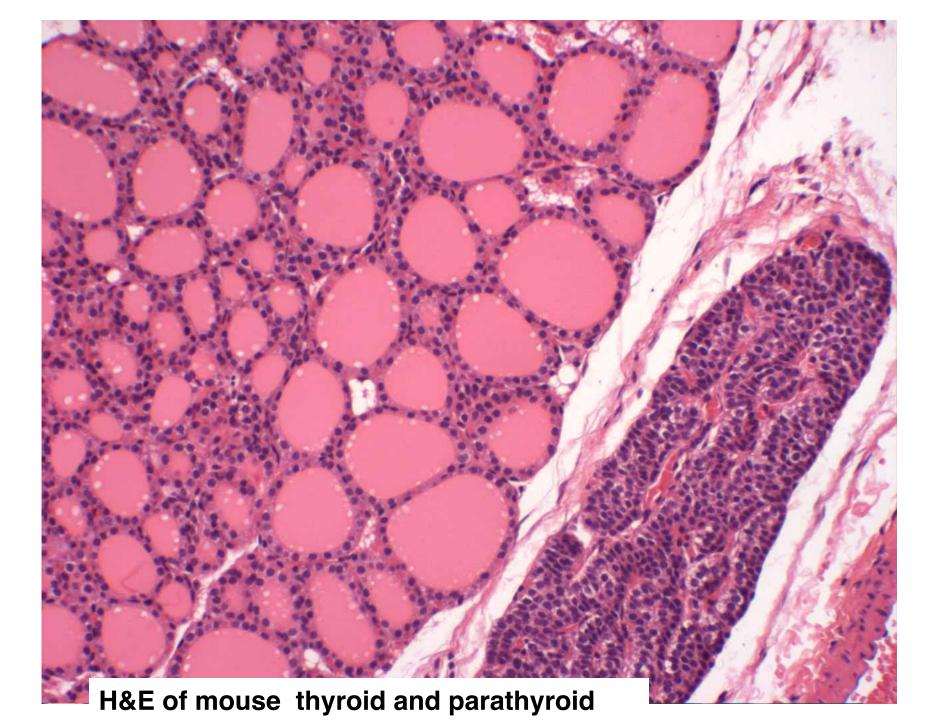

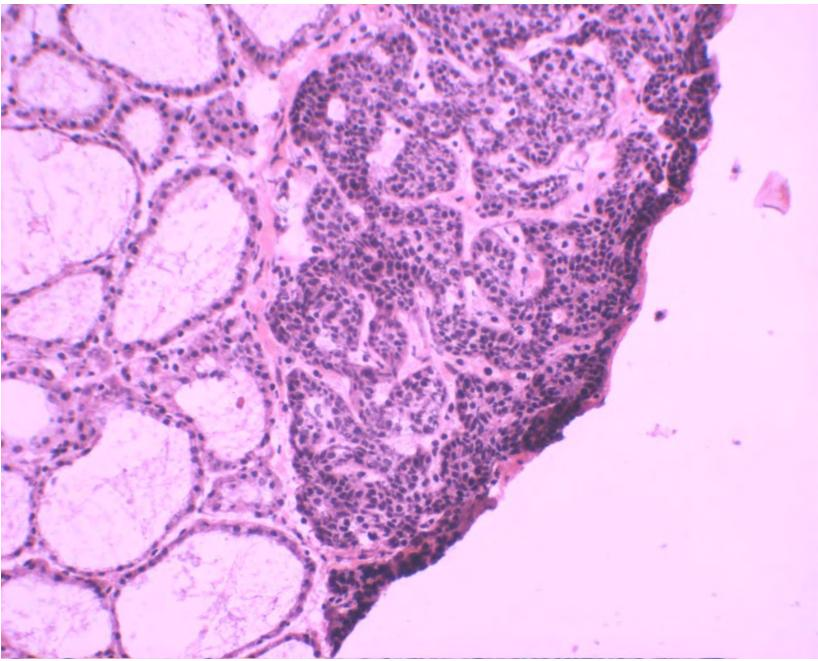

H&E of mouse thyroid and parathyroid

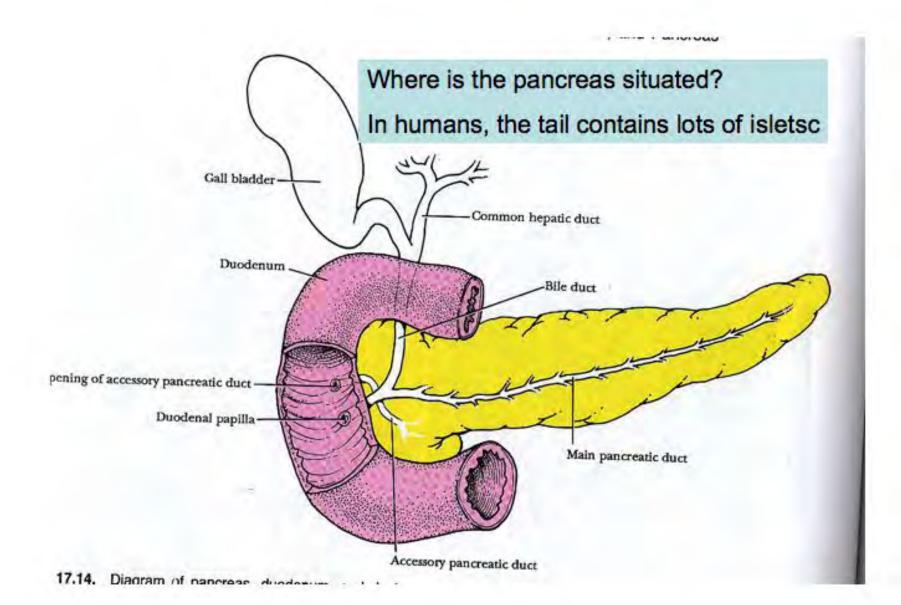

Microscopic view of Human pancreas

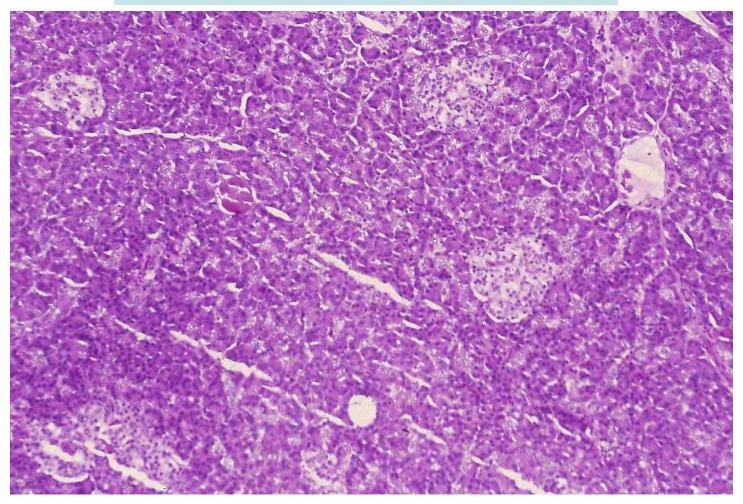

Immunohistochemistry showing insulin and glucagon producing cells in the Human pancreas

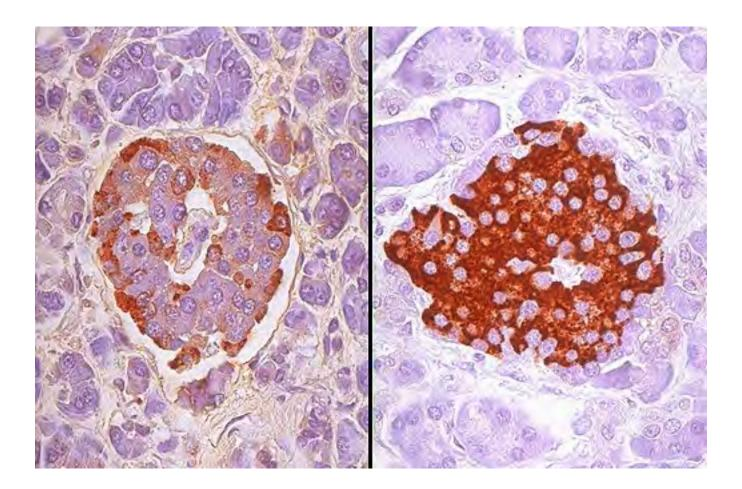

Pancreatic islets of Langerhans house three major cell types, each of which produces a different endocrine product:

*Alpha cells (A cells) secrete the hormone glucagon. •Beta cells (B cells) produce insulin and are the most abundant of the islet cells.

•Delta cells (D cells) secrete the hormone <u>somatostatin</u>, which is also produced by a number of other endocrine cells in the body

Aside from the insulin, glucagon and somatostatin, a number of other "minor" hormones have been identified as products of pancreatic islets cells (pancreatic polypeptide)

Islets are richly vascularized, allowing their secreted hormones ready access to the circulation. Although islets comprise only 1-2% of the mass of the pancreas, they receive about 10 to 15% of the pancreatic blood flow. Additionally, they are innervated by parasympathetic and sympathetic neurons, and nervous signals clearly modulate secretion of insulin and glucagon.

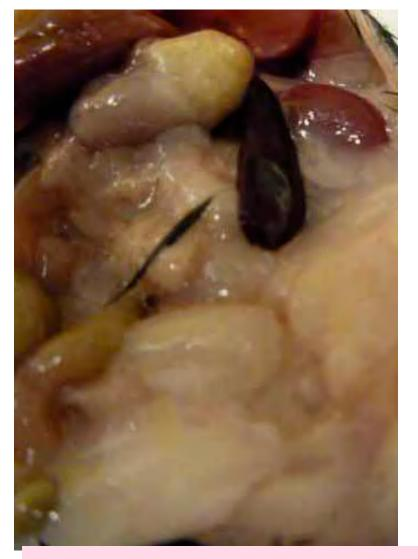

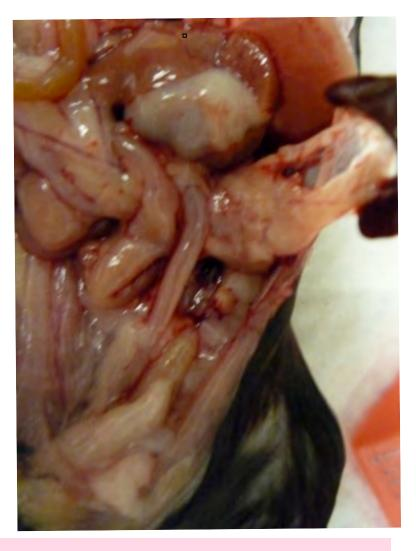

The Pancreas is close to the spleen

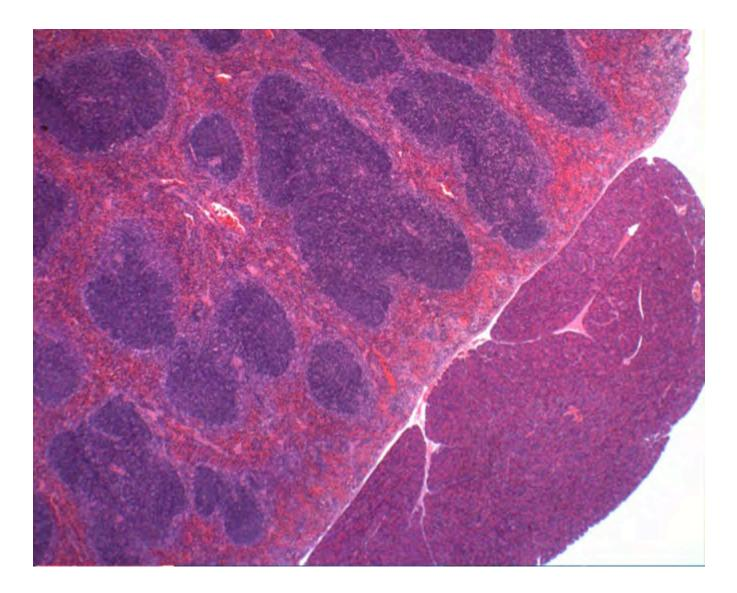

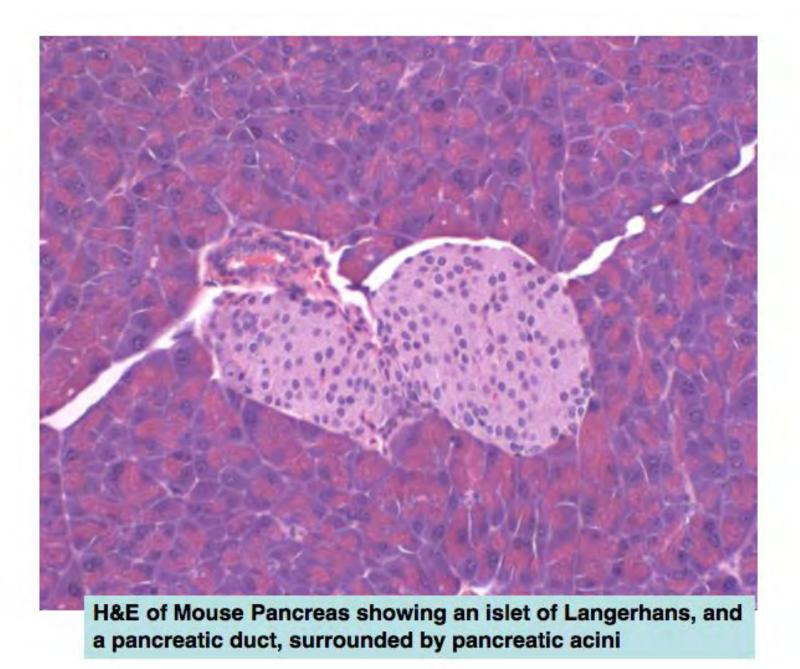

Adrenal glands

Adrenal glands are chiefly responsible for regulating the stress response through the synthesis of corticosteroids and catecholamines, including cortisol and adrenaline.

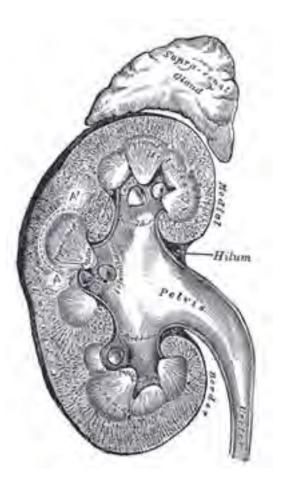

Human Adrenal gland, right

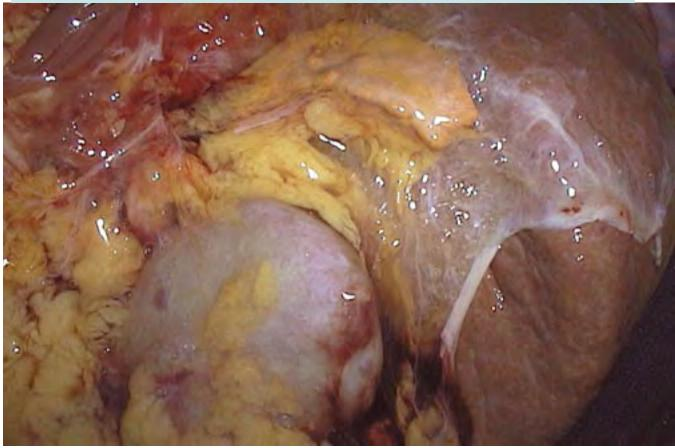

Webpath.utah

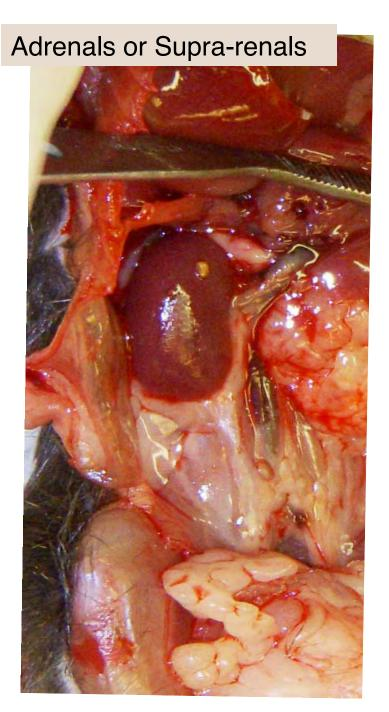

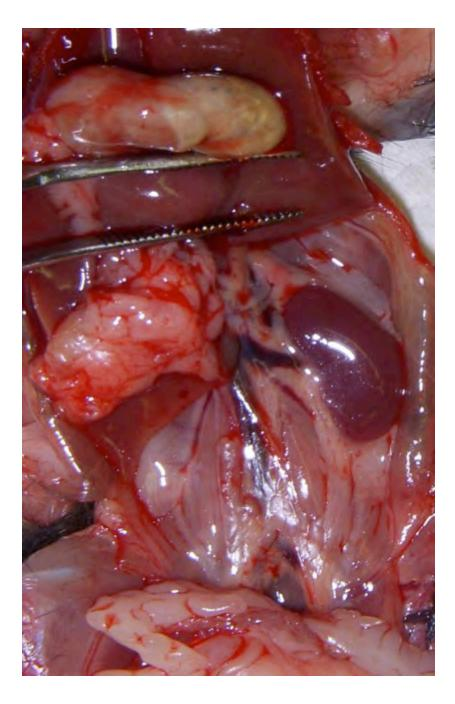

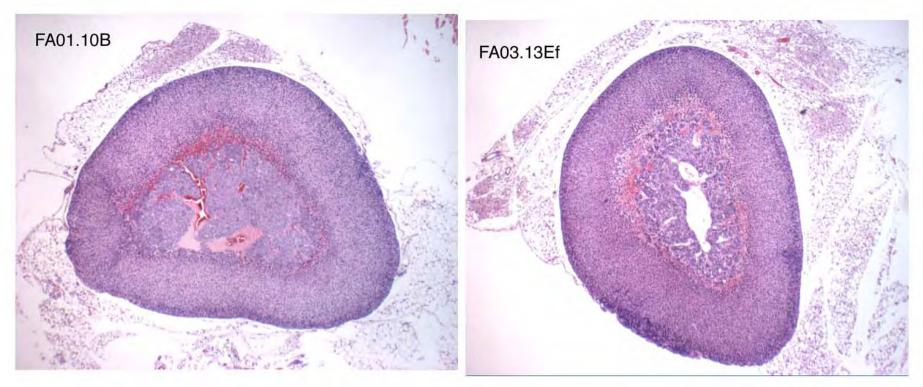

Adrenal from a Male mouse and from a Female mouse

ADRENAL GLANDS:

Despite their organization into a single gland, the medulla and cortex are functionally different endocrine organs, and have different embryological origins.

The medulla derives from ectoderm (neural crest), while the cortex develops from mesoderm

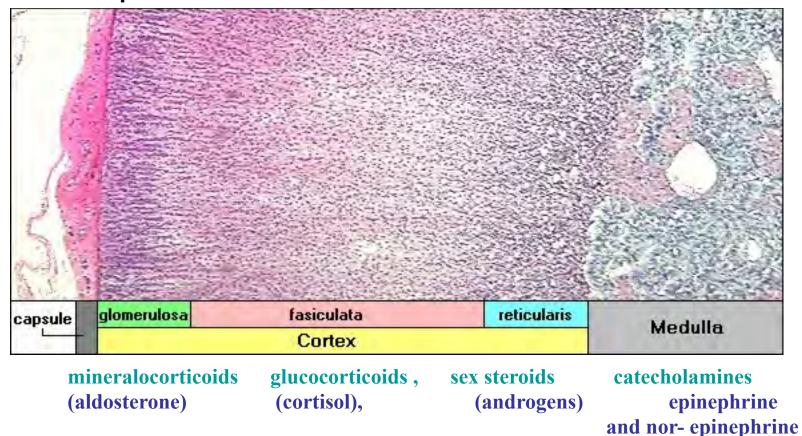

The adrenal cortex is a factory for steroid hormones.

In total, at least two to three dozen different steroids are synthesized and secreted from this tissue,

Class of Steroid Mineralocorticoids Glucocorticoids Sex steroids	Major Representative Aldosterone Cortisol Androgens	Physiologic Effects Na+, K+, water homeostasis Glucose homeostasis etc.
Cholesterol Pregnenolone Progesterone 17-hydroxypregnenolone		
17-hydroxyprogesterone Aldosterone Cortisol Androgens		

Androgens

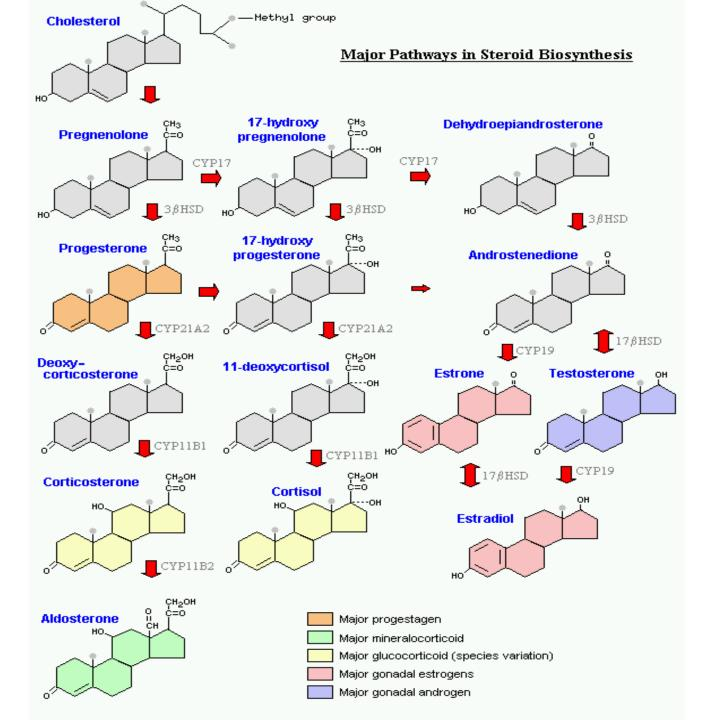

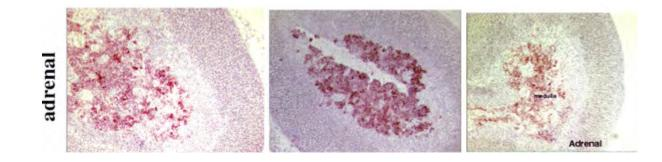

The Adrenal Medulla is made up of chromaffin cells which secrete: Epinephrine and Nor-epinephrine

Epinephrine is also known as adrenaline is a hormone and neurotransmitter [1] that participates in the "fight or flight" response of the sympathetic nervous system.

It is a catecholamine, a sympathomimetic monoamine produced by the adrenal glands from the amino acids phenylalanine and tyrosine.

Other Endocrine organs

Heart produces Atrial-natriuretic peptide (ANP)

Stomach and intestines produce Cholecystokinin (CCK) Gastrin, Ghrelin, Neuropeptide Y (NPY), Secretin Somatostatin

Liver produces Insulin-like growth factor (IGF) Angiotensinogen Thrombopoietin In males only: Testes Androgens (chiefly testosterone)

In females only

Ovarian follicle Estrogens (mainly estradiol)

Corpus luteum Progesterone Estrogens (mainly estradiol)

Placenta (when pregnant)

Progesterone Estrogens (mainly estriol)

Human chorionic gonadotropin (HCG)

Human placental lactogen (HPL)

Kidney: Renin Erythropoietin (EPO) Calcitriol (the active form of vitamin D 3 Skin produces Vitamin D 3(calciferol) **Adipose tissue** Leptin Estrogens (mainly estrone)

Endocrine cells situated in other organs include Gastrin producing or G cells in the stomach

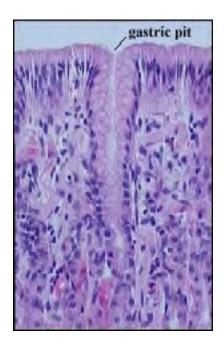

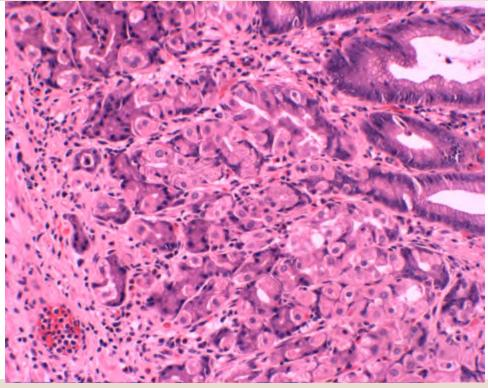

Four major types of secretory epithelial cells cover the surface of the stomach and extend down into gastric pits and glands:

* Mucous cells: secrete an alkaline mucus that protects the epithelium against shear stress and acid

- * Parietal cells: secrete hydrochloric acid and Intrinsic factor for Vit B12
- * Chief cells: secrete pepsin, renin and lipase to start the digestive process
- * G cells: secrete the hormone gastrin

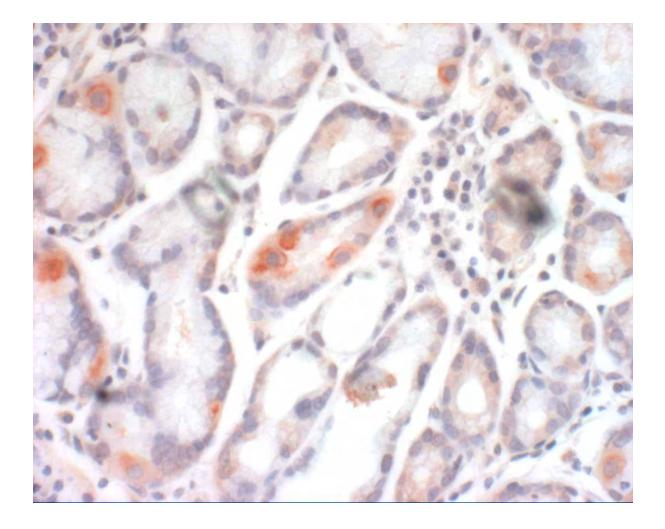

G cells in human stomach identified using IHC

Endocrine cells situated in other organs include those in the intestine

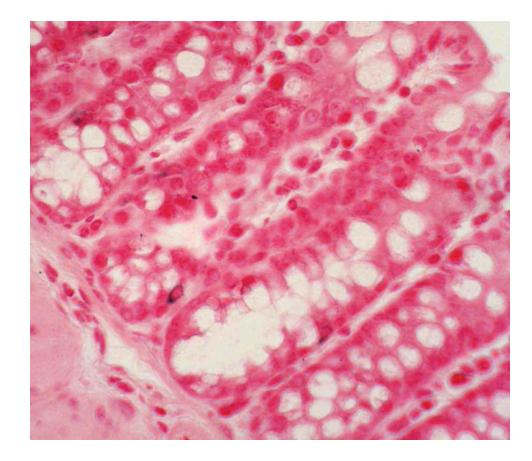

Changes that occur during Ovarian Follicle Maturation

FOLLICULAR PHASE Primary follicle

oocyte zona pellucida granulosa cells theca folliculi Secondary or antral follicle cumulus oophorus corona radiata Mature or Graafian follicle ovulation LUTEAL PHASE **Corpus luteum** granulosa lutein cells theca lutein cells (Corpus albicans)

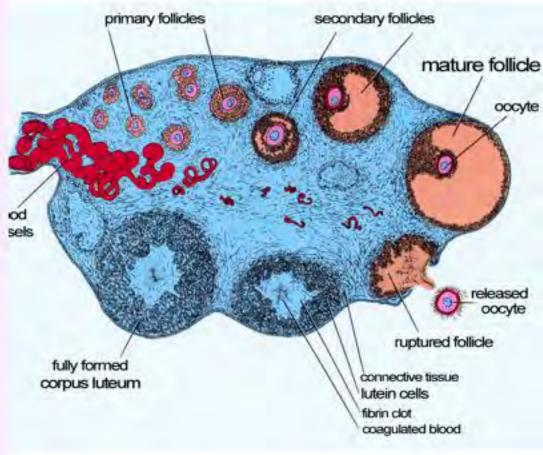

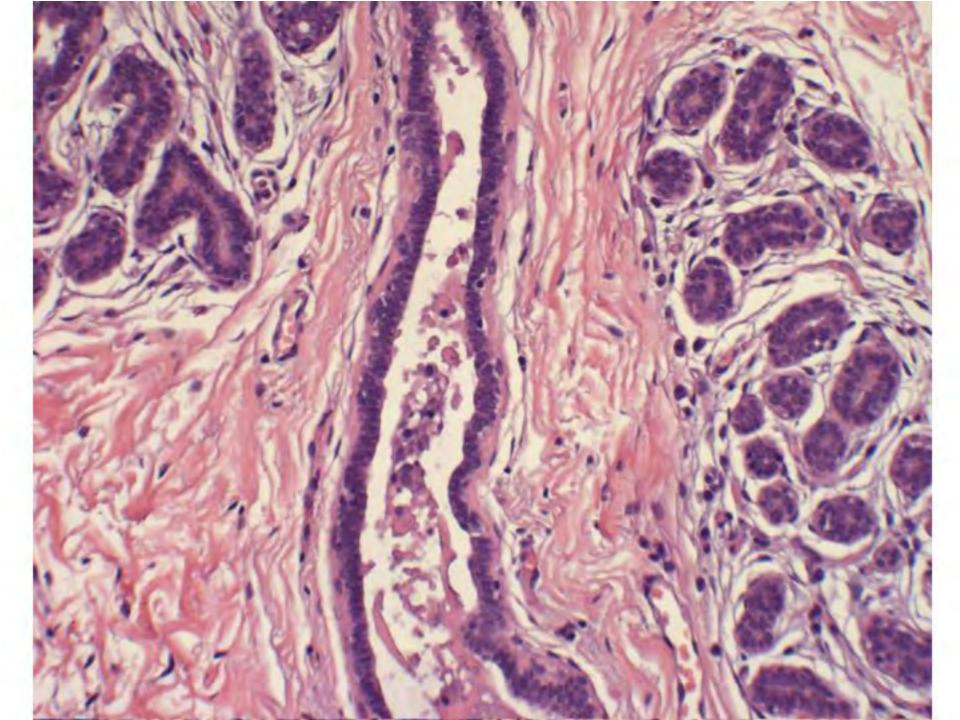

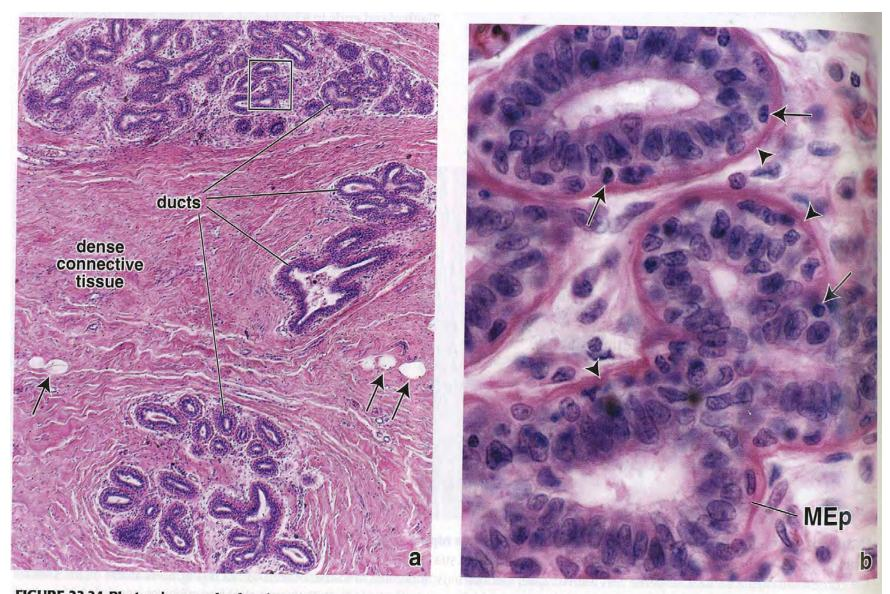

FIGURE 23.34 Photomicrograph of an inactive mammary gland. a. This low-magnification H&E-stained specimen shows several lobules

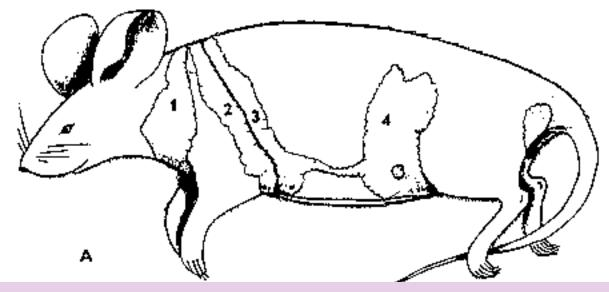

Location of the mammary glands in the mouse--#4 has adjacent lymph node to help with identification



White Adipose Tissue (WAT): Adult adipose tissue contains lipids that dissolve during processing into paraffin.

WAT is unilocular and appears like empty vacuoles on H&E

Brown Adipose Tissue (BAT): abundant in the embryo, in the interscapular area. BAT is multilocular and serves as a source of heat in hybernating animals. The cells contain abundant mitochondria and thus appear pink on H&E.

FROZEN sections of fat: DIFFICULT

Adipose tissue has to be fixed FLAT and processed into paraffin blocks. Thus fat cells look empty on paraffin sections, material dissolved during processing

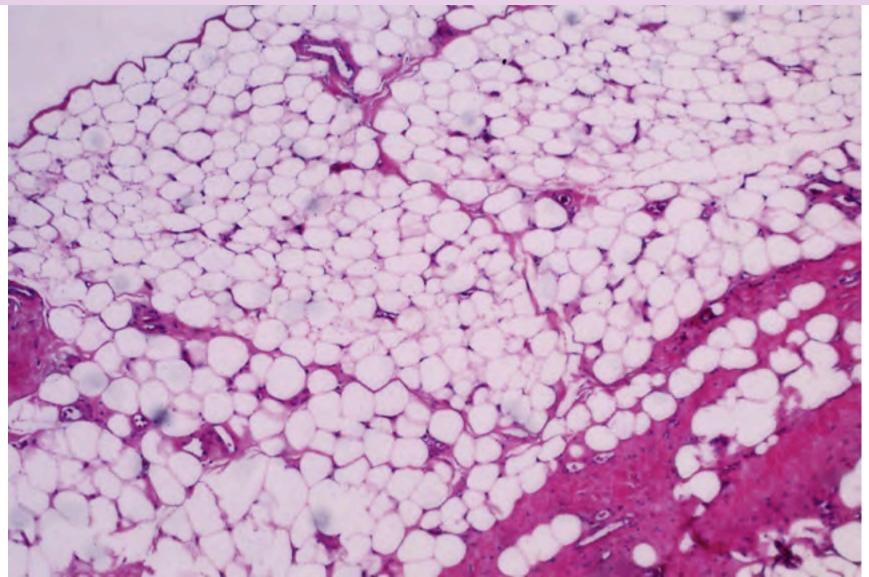

Brown adipose tissue

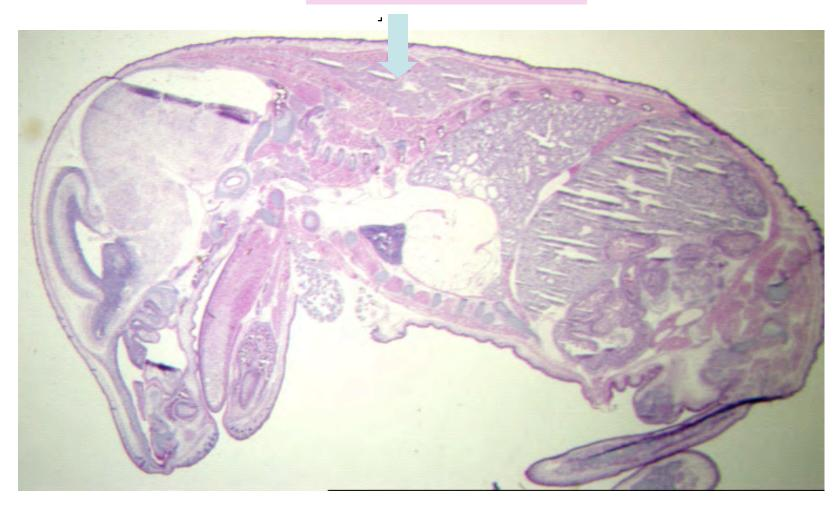

Frozen sections (Sagittal) of embryo d 14.5) at the midline (thymus is visible)

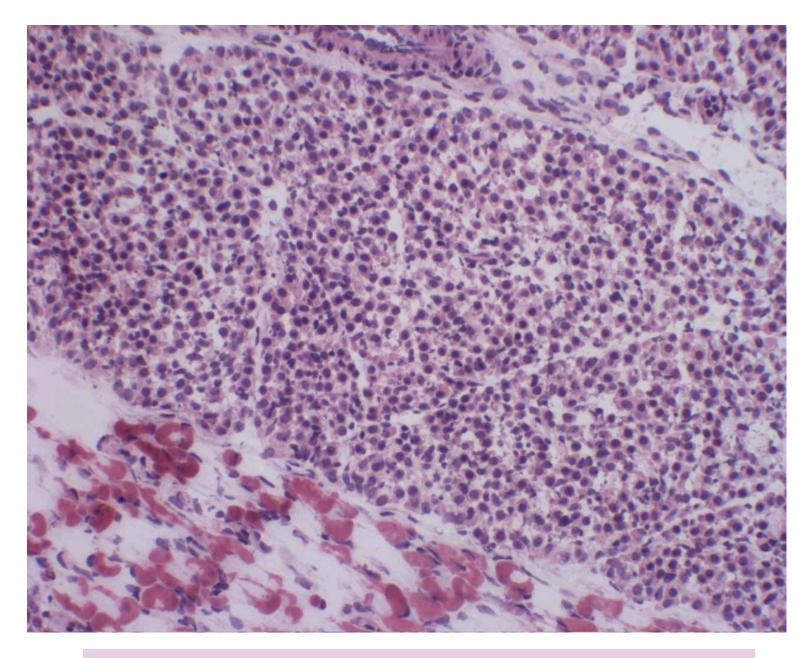

H&E of brown fat--confirm by doing an oil red O stain

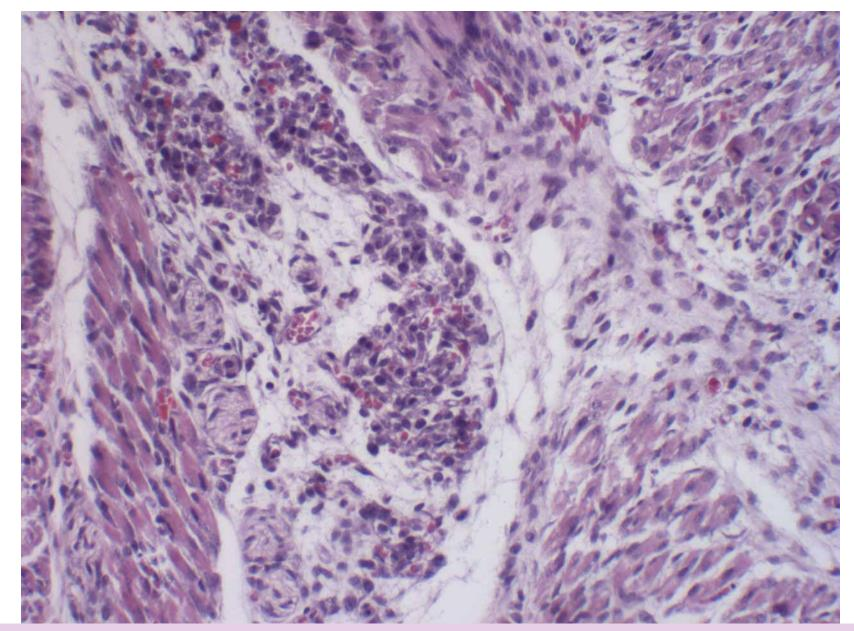

H&E of brown fat in a mutant mouse, show that is deficient--confirm by doing an oil red O stain

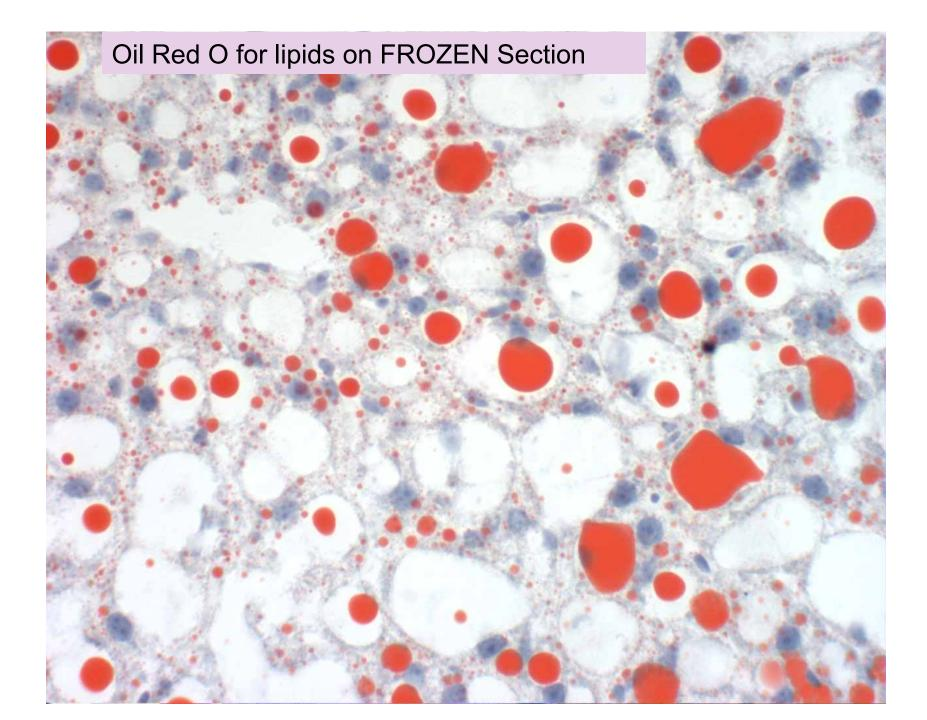

Cannot do Oil Red O on paraffin sections

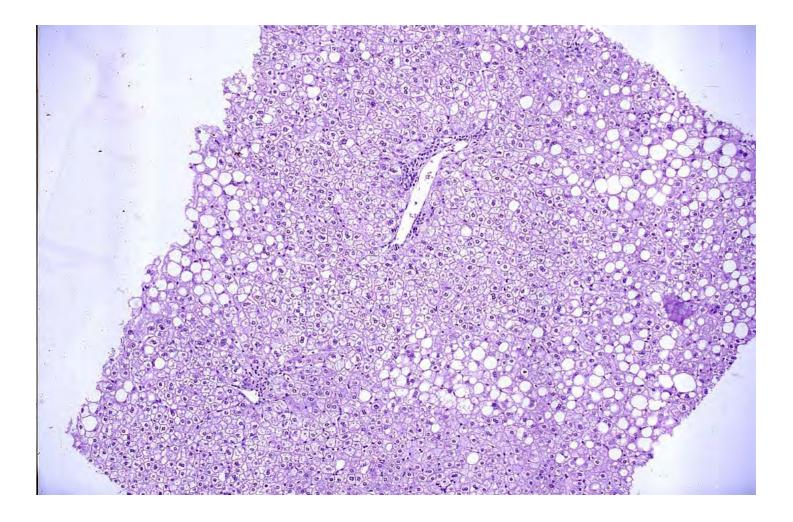

Special Stains in histology

Hematoxylin and Eosin is a routine standard stain that is done to check morphology and to help with diagnosis

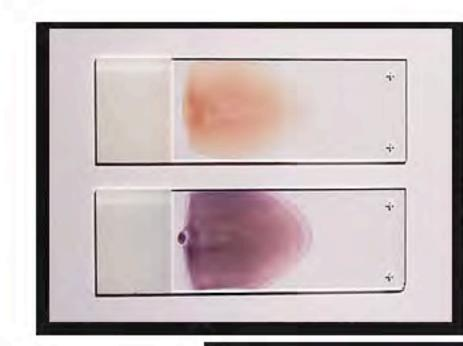

Unstained blood smear

Giemsa-Wright stained blood smear

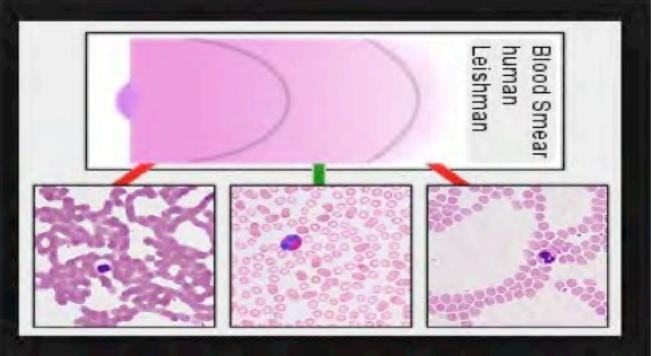

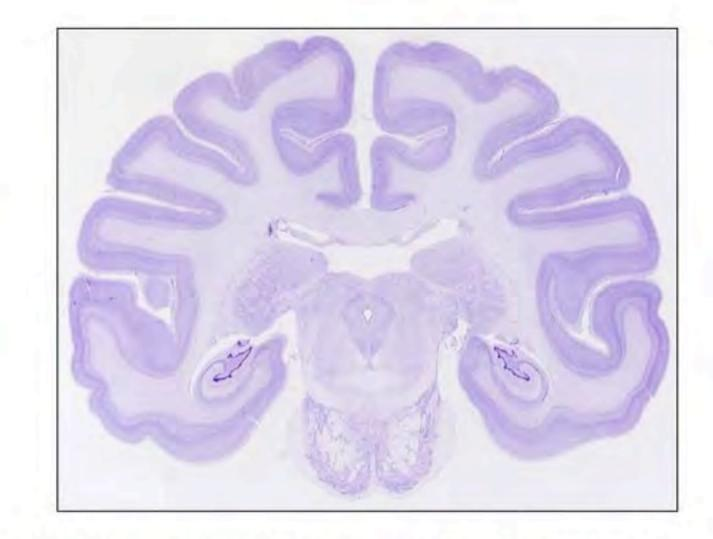

Nissl stain (e.g., cresyl violet, thionin, azure) stains nuclei acids (DNA and RNA). This stain is useful for viewing cell sizes and numbers. Note the position of the hippocampus http://www.neuroscienceassociates.com/Stains/weil_myelin.htm

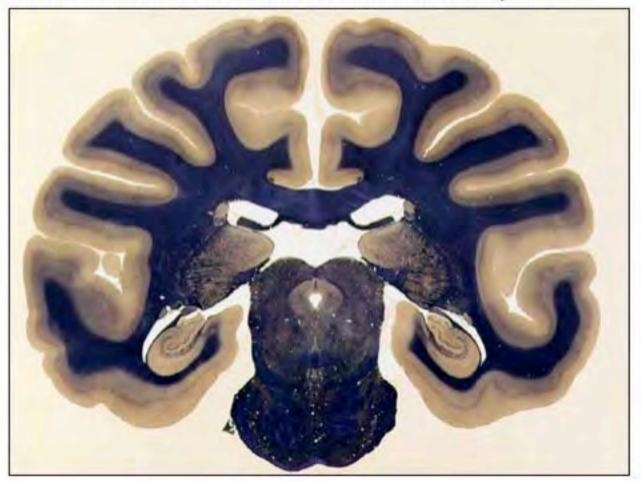

Myelin stain of Human brain

White Matter paraffin sections of Mouse Brain: Myelin stain

Luxol Fast Blue (LFB) for myelin

The PAS stain identifies the mucus producing goblet cells in human colon

PAS of kidney to demonstrate carbohydrate-rich accumulations in abnormal glomeruli

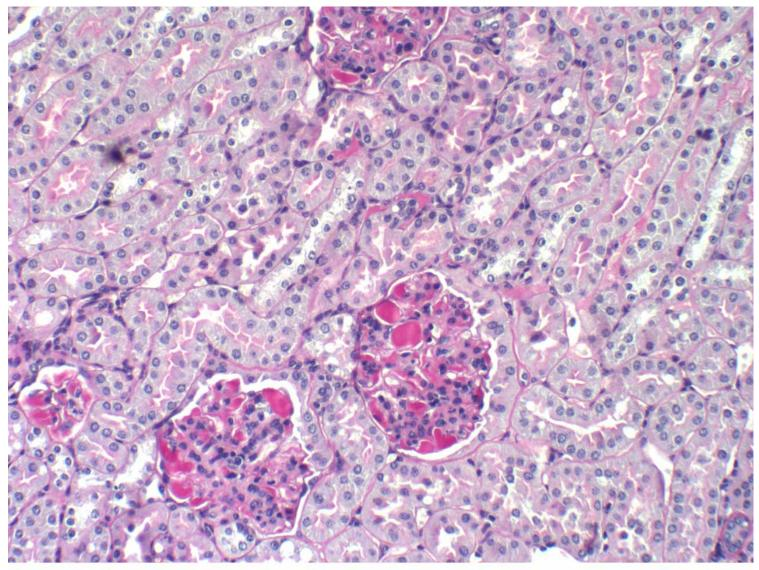

Periodic Acid Schiff on paraffin sections of Mouse Lung

Mouse models of asthma induces inflammation

Normal mouse bronchioles have no mucus secreting cells.

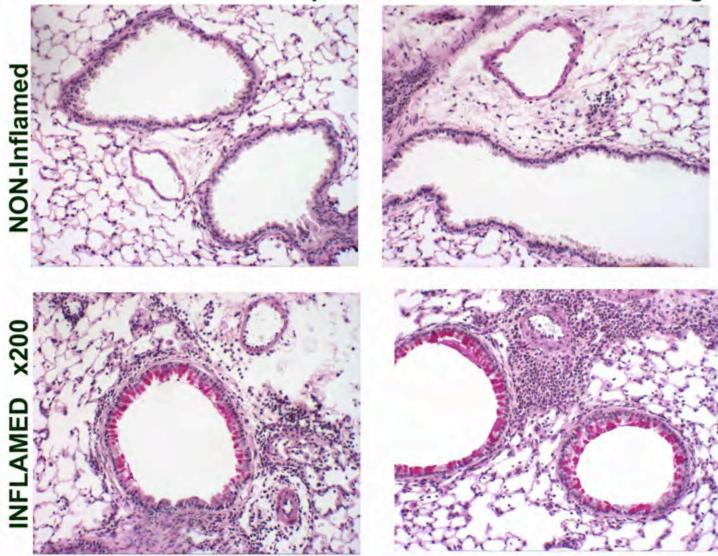

Inflammation induces the bronchial epithelial cells to make mucus, demonstrated using the PAS stain

Mucin identified with Alcian Blue in

Small intestine and in

Colon

Nuclei are stained with nuclear fast red

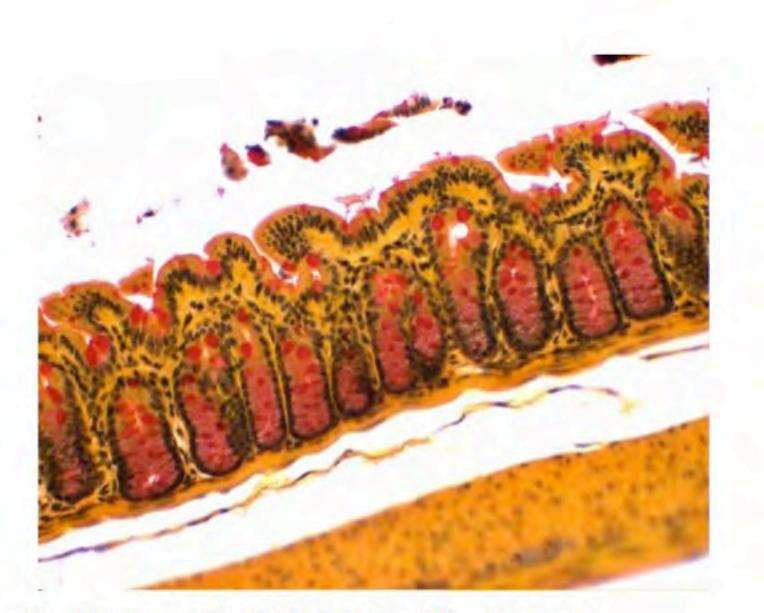

The Mucin and the PAS stain identifies the mucus producing goblet cells in colon and small intestine

Trichrome stains are used to identify scarring and repair in tissue that occurs after any injury

Liver fibrosis paraffin sections H&E

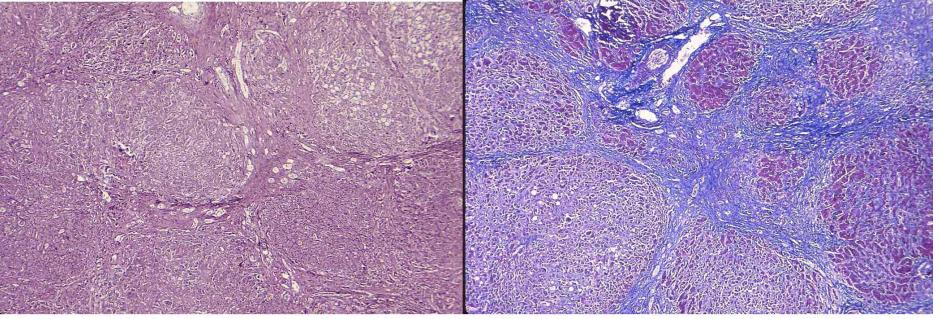

Trichrome

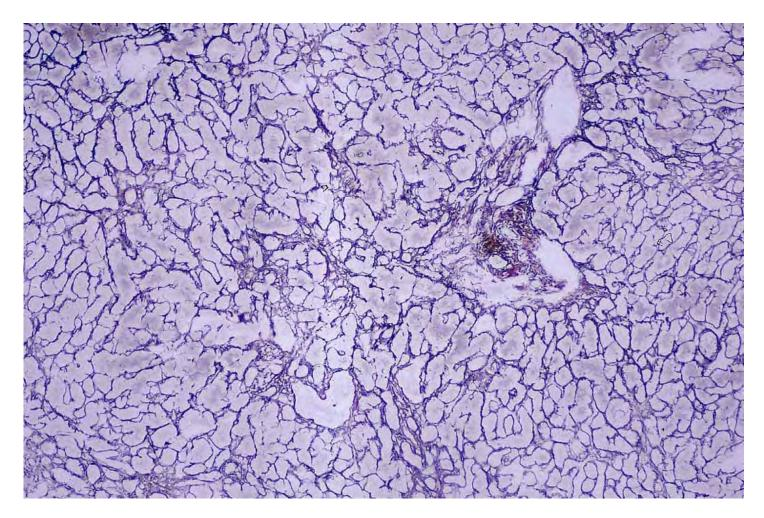

Silver stain to demonstrate reticulin supporting tissue

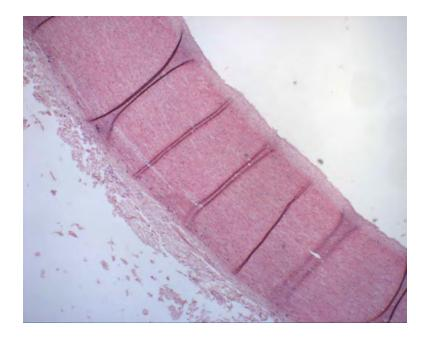

Human aorta: H&E and Elastic stain This is a large vessel with abundant elastic fibers to contribute strength

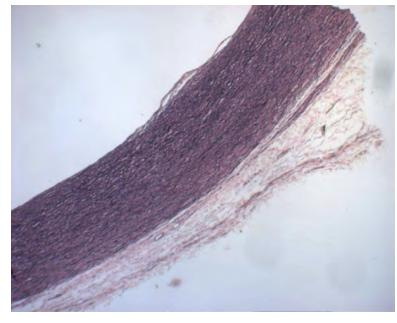

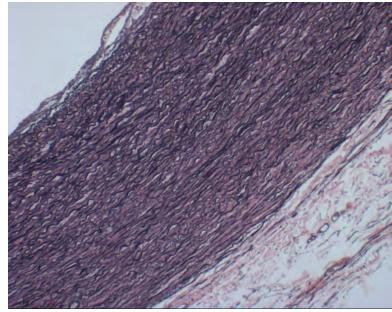



Human Skeletal muscle with PhosphoTuncsticAcidHematoxylin PTAH stain to demonstrate striations

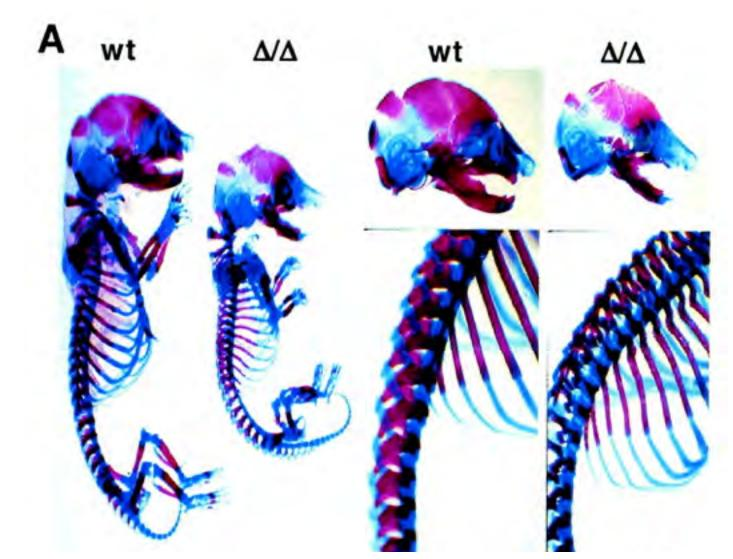

AlizarinRed to identify Bone

Alcian Blue cartilage –Safranin O is a red-orange stain for cartilage

USE OF HISTOCHEMISTRY TO DETECT DIFFERENCES DETECTED ON ROUTINE H&E STAINS wt Δ/Δ

plate

epiphyseal

H&E

D wt TRAP stain for osteoclasts epiphyseal plate

epiphyseal

plate

Immunohistochemistry to identify specific cell types, using antibodies

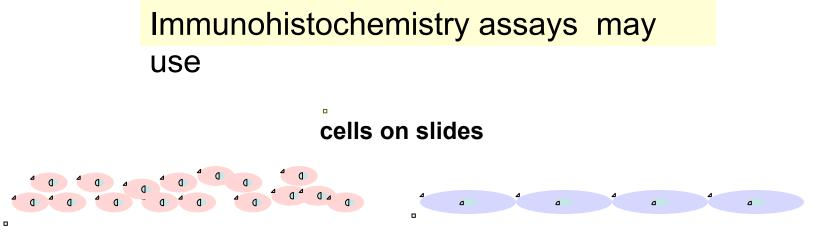

Cells grown, spun into a pellet, frozen or paraffin embedded and sectioned Cells grown as a monolayer

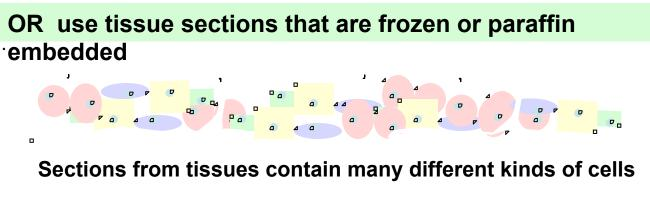

as well as extra-cellular matrix components

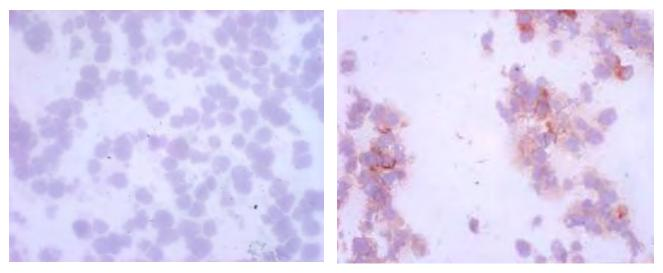

Negative controlandPositive control:293 cells untransfected or transfected with (----) plasmid,immunostained with the same antibody

Tissue section immunostained on the same slide with the same antibody

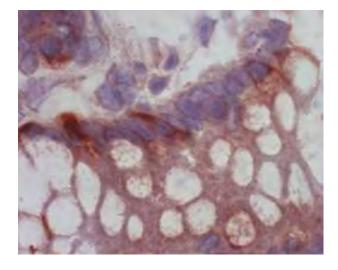

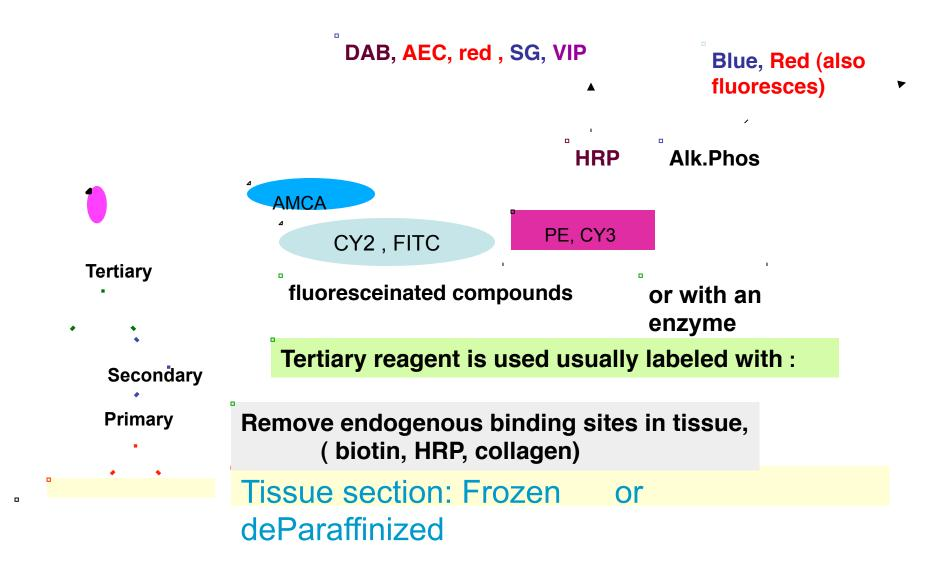

What are the cell / tissue types you will see in breast tissue?

Cuboidal cells--keratin positive

Myofibroblast cells--Smooth muscle actin

Adipocytes

Blood vessels-CD31

Fibroblasts--vimentin

Nerve fibers—neuron specific enolase

Innate immune cells—CD45

Normal breast ducts and alveoli have an Inner layer of cuboidal epithelial cells (keratin+) and an Outer layer of myoepithelial cells (smooth muscle actin)

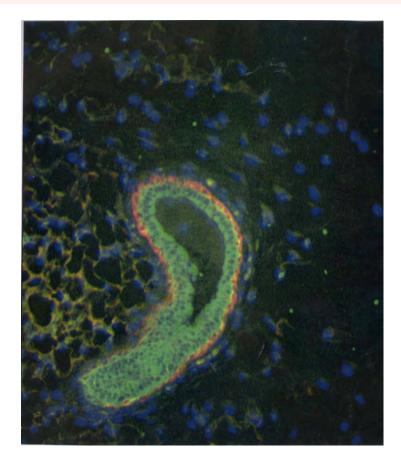

Frozen sections of Human Tonsil H&E for morphology IgG negative control

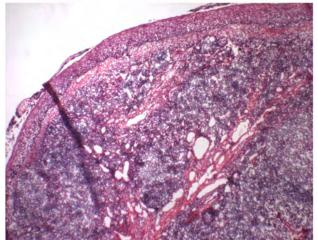

squamous epithelium anti-Keratin (epithelial)

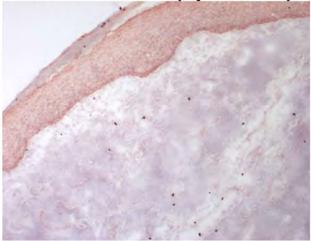

lymphoid cells demonstrate anti-CD45 binding

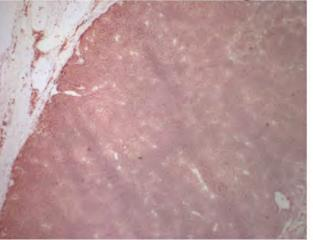

scale bar = 500 microns

IgG negative control anti-CD45 (leukocytes)

scale bar = 500 microns Magnification x40

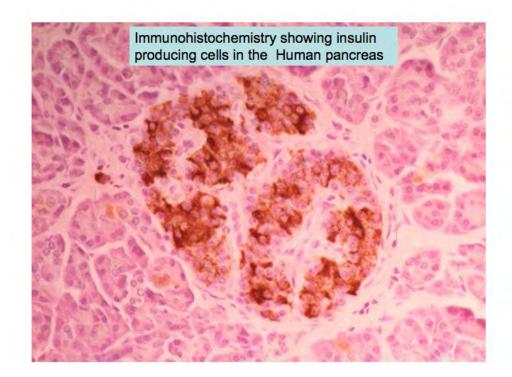

adrenal

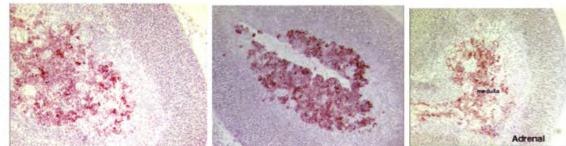

Astroglia/astrocytes in paraffin sections of Mouse Brain with anti-Glial-Fibrillary Acidic Protein antibody

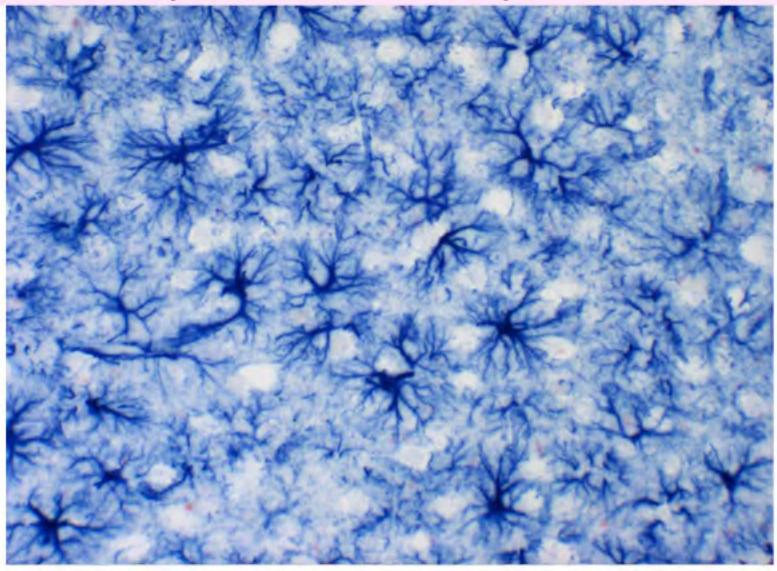

Hematopoietic cells are positive controls for commonly used markers in immunostains of tissues

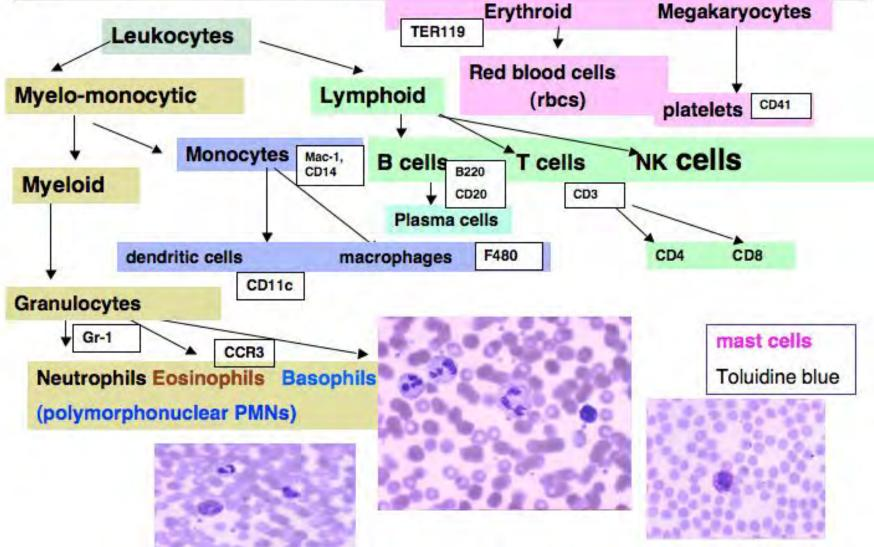

EXAMPLES OF IMMUNOfluorescence STAINS ON MOUSE SPLEEN SECTIONS

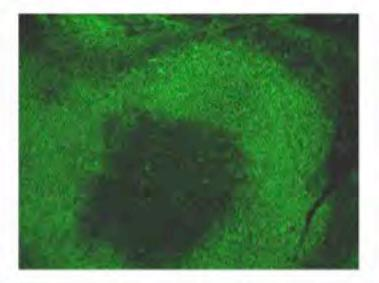

B cell marker B220 on frozen section of mouse spleen, marking the outer aspect of lymphoid follicle

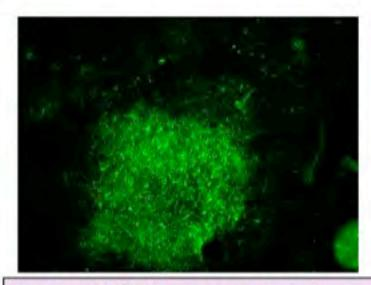

FITC-anti CD4 on frozen sections of wild type mouse spleen

EXAMPLE OF IMMUNOenzyme STAINS FOR MACROPHAGES IN MOUSE SPLEEN

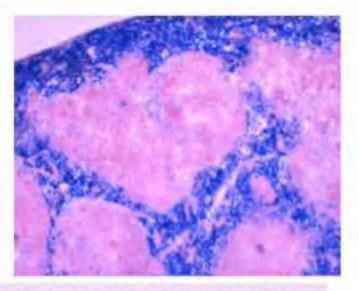

Biotinylated anti F480 on frozen section of spleen, detected with alkaline phosphatase conjugated streptavidin, Vector Blue substrate and nuclear fast red counterstain

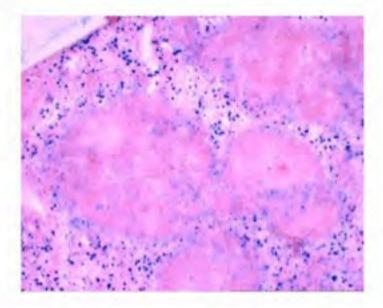

Biotinylated anti Mac 1 on frozen section of spleen, detected with alkaline phosphatase conjugated streptavidin, Vector Blue substrate and nuclear fast red counterstain

IMMUNOHISTOCHEMISTRY

is an important adjunct to histopathologic evaluation Epithelium: Keratins

--pan-keratin

and antibodies to keratins of different molecular weights

Supporting connective tissues:

--Vimentin--fibroblasts, blood vessels

--vWF, CD31 (PECAM)-- endothelial cells of blood vessels

Hematopoeitic tissues: CD45, B220, CD3, F Gr-1, CD41

Muscle: desmin, smooth muscle actin

Neural: GFAP, NeuN, F480/Mac-1, MBP, NSE